

# SEVERE ACUTE PANCREATITIS COMPLICATING ACUTE HEPATITIS A IN A CHILD

Gautam Ray DM & DNB<sup>1</sup>, Debashis Bandopadhyay MD<sup>2</sup>

<sup>1</sup>*Gastroenterology Unit, Department of Medicine, B.R.Singh Hospital, Eastern Railway, Sealdah, Kolkata*

<sup>2</sup>*Department of Pediatrics, B.R.Singh Hospital, Eastern Railway, Sealdah, Kolkata*

## ABSTRACT

The case of a young girl who developed acute pancreatitis in the course of acute hepatitis A is reported along with relevant literature review. The rarity of this complication in children (compared to young adults) even in endemic areas where water borne viral hepatitis affects large number of children is highlighted.

**Key words:** pancreatitis, hepatitis A, child

## INTRODUCTION

The incidence of acute pancreatitis complicating non fulminant acute viral hepatitis A and that of acute viral hepatitis as etiology of acute pancreatitis (2,3) are both low. It is mostly reported in adolescents and young males but rarely in children. (4-7) According to incidence, the etiologies of acute pancreatitis are different in children than adults. Infection (including viral), trauma, systemic and metabolic diseases as well as congenital and hereditary pancreatic disorders are common causes in children. A recent pediatric series describes acute pancreatitis to be associated with hepatitis A in only 8.3% cases. (3) We report the case of an 8-year-old girl with acute hepatitis A who developed acute pancreatitis with fluid collection early in the course but had uneventful recovery with the relevant literature review.

## CASE REPORT

A previously healthy 8-year-old girl had a bout of fever with prodrome followed by mild epigastric discomfort. She became icteric after another 2 days.

The abdominal discomfort gradually increased in severity and was associated with vomiting which needed hospitalisation of the child on the sixth day. The pain was boring in nature, radiated to the back, persisting throughout the day with the child lying curled up on her side in bed and feeling better when sitting up and stooping forward.

On examination she was icteric and distressed by the pain. Epigastrium was tender, bowel sounds were sluggish but no mass was palpable. Vitals were stable. The family members denied any history of recent abdominal trauma, drug intake, surgery, vaccination, blood transfusion, diarrhoea or worm expulsion, rash, parotid swelling and any family history of hyperlipidemia, gallstone or pancreatic diseases.

Blood investigations were as follows: Hemoglobin 12.8 gm%, total leukocyte count (TLC) 14,900/cu.mm, neutrophil 80%, lymphocyte 18%, eosinophil 2%, serum bilirubin 15.4 (direct 13.1, indirect 2.3) mg/dl, alanine aminotransferase 2910 IU/dl, aspartate aminotransferase 2500 IU/dl, alkaline phosphatase 318 IU/dl, amylase 771 IU/dl (normal less than 170), lipase 1752 IU/dl (normal less than 30), urea 10 mg/dl, creatinine 0.3 mg/dl,

triglyceride 120 mg/dl, calcium 9.8 mg/dl, phosphorus 4.1 mg/dl, C Reactive protein 22 U/dl (normal < 6), malarial parasites and antigens were negative. Serologic studies revealed negative results for Widal test, Dengue serology, HBsAg, AntiHCV, IgMAntiHEV and positive IgMAnti HAV. Radiologic investigations were as follows: USG abdomen – pancreatic edema, thick gallbladder wall but no gallstone or sludge, Contrast enhanced CT Scan abdomen (Fig. 1) – edematous pancreatitis with collection in tail of pancreas and left paracolic gutter (Balthazar grade D), bilateral mild pleural effusion, mild hepatomegaly and normal gallbladder. A MRCP study did not reveal any pancreas divisum, choledochal cyst or chronic pancreatitis.



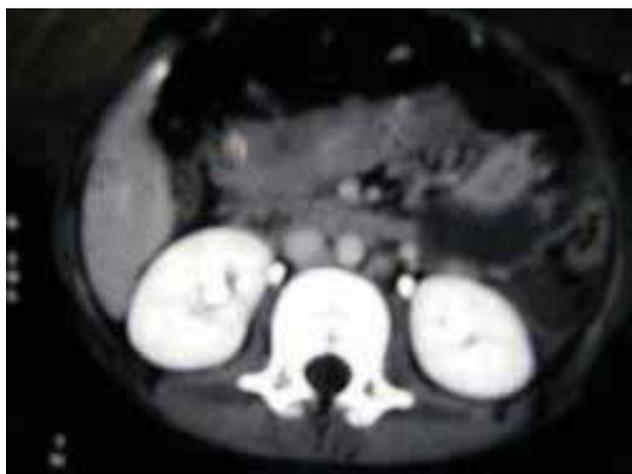

**FIGURE 1.** Contrast enhanced CT Scan of abdomen showing collection in tail of pancreas and left paracolic gutter

With conservative treatment the pain and vomiting decreased over next 2 days and she was able to eat food from the 3<sup>rd</sup> day. Repeat blood investigations on day 4 of hospitalisation were: haemoglobin 12.6 gm/dl, TLC 10,600/cu.mm, neutrophil 65%, lymphocyte 30%, eosinophil 3%, monocyte 2%, total serum bilirubin 13 gm/dl, aspartate aminotransferase 49 IU/dl, alanine aminotransferase 79 IU/dl, amylase 360 IU/dl, lipase 600 IU/dl. Further course was uneventful and she was discharged after 8 days.

## DISCUSSION

Association of acute pancreatitis and hepatitis A is sufficiently rare to be highlighted only as case reports and recently as small case series. (1-15) Of all the documented cases of such association, most have been in adolescents and young adults where the pancreatitis was mild, developed early in course of hepatitis and followed uneventful recovery. Reports are even rarer in children below the age of 10 years, only 5 cases (including the present one) (4-7) have been cited.

These few childhood cases have been reported from countries endemic for viral hepatitis which is surprising since hepatitis A is a disease primarily of children in these countries. In this context, it is worthwhile to note that for a similar endemic hepatitis E virus causing acute hepatitis, although associated occurrence of acute pancreatitis is being increasingly reported in adolescent and young adults, (2) but only very recently a single case in a child less than 10 years age have been reported. (16)

The course of pancreatitis in all these children were like their older counterparts except one (7) where the pancreatitis was severe mimicking acute abdomen. In the present case also the pancreatitis developed early in the course of hepatitis and although clinically mild but radiologically it was severe (Balthazar grade D). Even then the clinical recovery was very quick and uneventful. Similar associated pleural effusion have been previously reported, possibly the result of fluid sequestration associated with acute pancreatitis. (5,7)

Do these facts mean that children are less prone to pancreatic affliction by the hepatitis viruses A and E? It is seen that compared to those above 10 years of age, the overall incidence of acute pancreatitis (due to all etiologies) below the age of 10 is much less and even in this group of children, there is a decreasing trend in incidence and severity in younger age. (3,17,18) This fact may be reflected in case of the viruses also and might possibly be related to (a) immaturity of the immune system in young children which protects the pancreas from cytokine mediated injury occurring in acute pancreatitis, (b) low pancreatotropism of the viruses in children, (c) occurrence in only those children who have a genetic predisposition to pancreatitis.

## REFERENCES

1. Jain P, Nijhawan S, Rai RR, Nepalia S, Mathur A – Acute pancreatitis in acute viral hepatitis. *World J Gastroenterol*. 2007 Nov 21;13(43):5741-4.
2. Bhagat S, Wadhawan M, Sud R, Arora A – Hepatitis viruses causing pancreatitis and hepatitis: a case series and review of literature. *Pancreas* 2008 May;36(4):424-7.
3. Sánchez-Ramírez CA, Larrosa-Haro A, Flores-Martínez S, Sánchez-Corona J, Villa-Gómez A, Macías-Rosales R – Acute and recurrent pancreatitis in children: etiological factors. *Acta Paediatr*. 2007 Apr; 96(4):534-7.
4. Agarwal KS, Puliyeel JM, Mathew A, Lahoti D, Gupta R – Acute pancreatitis with cholestatic hepatitis: an unusual manifestation of hepatitis A. *Ann Trop Paediatr*. 1999 Dec;19(4):391-4.
5. Mishra A, Saigal S, Gupta R Sarin SK – Acute pancreatitis associated with viral hepatitis: a report of six cases with review of literature. *Am J Gastroenterol*. 1999 Aug;94(8):2292-5. 6. Shrier LA, Karpen SJ, McEvoy C – Acute pancreatitis associated with acute hepatitis A in a young child. *J Pediatr*. 1995 Jan;126(1):57-9
6. Ertekin V, Selimoglu MA, Konak M, Orbak Z – Association of hepatitis A and acute pancreatitis presenting as acute abdomen. *Pancreas* 2005 Oct;31(3):298-9.
7. Rajesh G, Nair AS, Narayanan VA, Balakrishnan V – Acute pancreatitis in viral infections, with possible progression to chronic pancreatitis. *Indian J Gastroenterol*. 2008 Jul-Aug;27(4):162-4.
8. Basaranoglu M, Balci NC, Klör HU – Gallbladder sludge and acute pancreatitis induced by acute hepatitis A. *Pancreatol*. 2006;6(1-2):141-4.
9. Batra Y, Chakravarty S, Bhatt G – Severe acute pancreatitis associated with acute hepatitis A: a case report. *Trop Gastroenterol*. 2003 Jan-Mar;24(1):27-8.
10. Khanna S, Vij JC – Severe acute pancreatitis due to hepatitis A virus infection in a patient of acute viral hepatitis. *Trop Gastroenterol*. 2003 Jan-Mar;24(1):25-6.
11. Sood A, Midha V – Hepatitis A and acute pancreatitis. *J Assoc Physicians India*. 1999 Jul;47(7):736-7.
12. Amarapurkar DN, Begani MM, Mirchandani K – Acute pancreatitis in hepatitis A infection. *Trop Gastroenterol*. 1996 Jan-Mar;17(1):30-1.
13. Davis TV, Keeffe EB – Acute pancreatitis associated with acute hepatitis A. *Am J Gastroenterol*. 1992 Nov;87(11):1648-50.
14. Lopez Morante A, Rodriguez de Lope C, San Miguel G, Pons Romero F – Acute pancreatitis in hepatitis A infection. *Postgrad Med J*. 1986 May;62(727):407-8.
15. Thapa R, Biswas B, Mallick D, Ghosh A – Acute Pancreatitis-- Complicating Hepatitis E Virus Infection in a 7-Year-Old Boy With Glucose 6 Phosphate Dehydrogenase Deficiency. *Clin Pediatr (Phila)*. 2009 Jan 7. Epub ahead of print.
16. Nydegger A, Heine RG, Ranuh R, Gegati-Levy R, Cramer J, Oliver MR – Changing incidence of acute pancreatitis: 10-year experience at the Royal Children's Hospital, Melbourne. *J Gastroenterol Hepatol*. 2007 Aug;22(8):1313-6.
17. Kandula L, Lowe ME – Etiology and outcome of acute pancreatitis in infants and toddlers. *J Pediatr*. 2008 Jan;152(1):106-10.